

Examination report

25 October 2019

Dr William TREMBLAY*

06.06.06.06.06

University diploma of otology



CENTRE
MÉDICAL
du CHÂTEAU

Thomas DAVIS*

Male

Born 14 March 1979

Notes: Inspection of the right and left external auditory canals and eardrums.
No pathology detected.

Conclusion: Normal otoscopic examination.



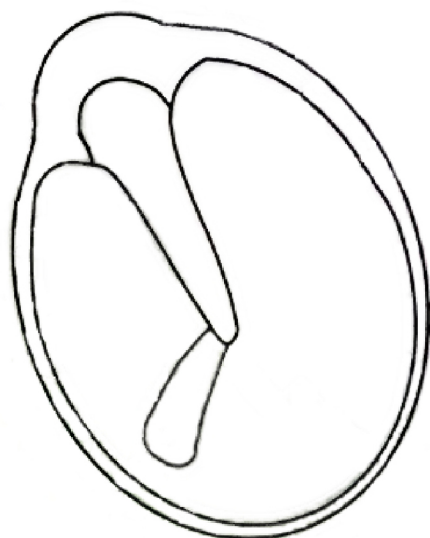

Examination report

25 October 2019

Thomas DAVIS*

Male

Born 14 March 1979



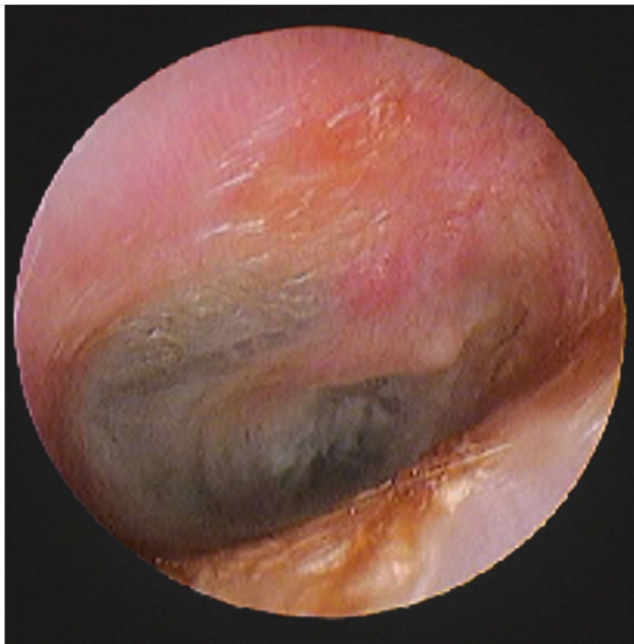

Left eardrum



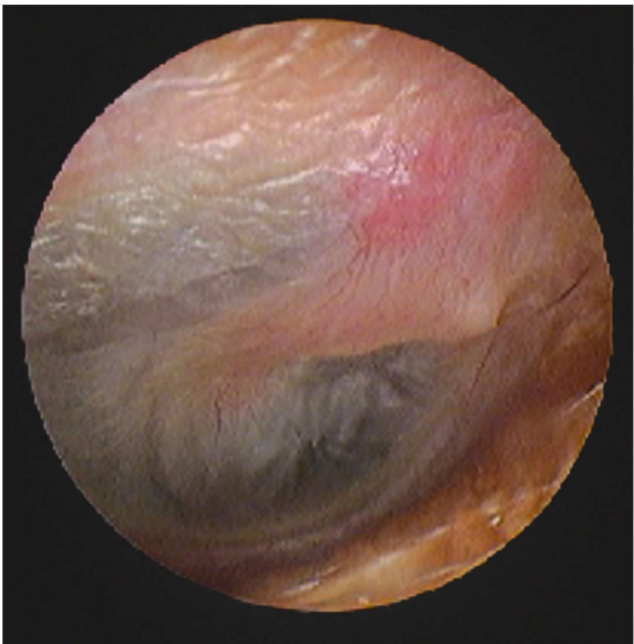

Left eardrum



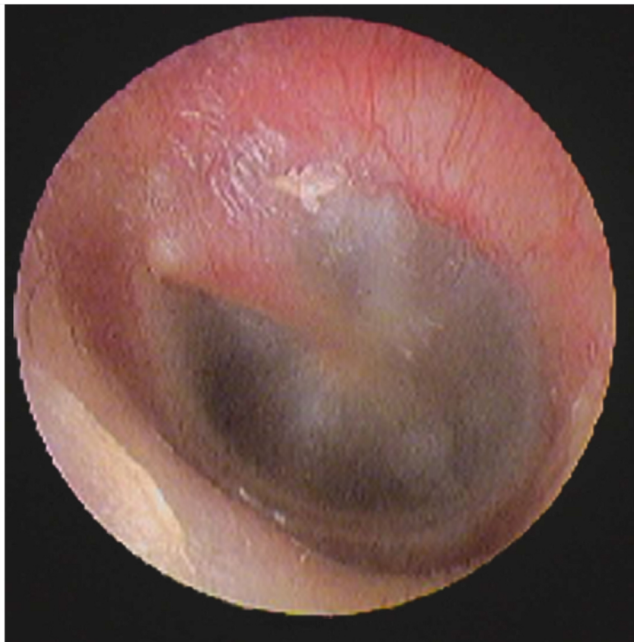

Right eardrum



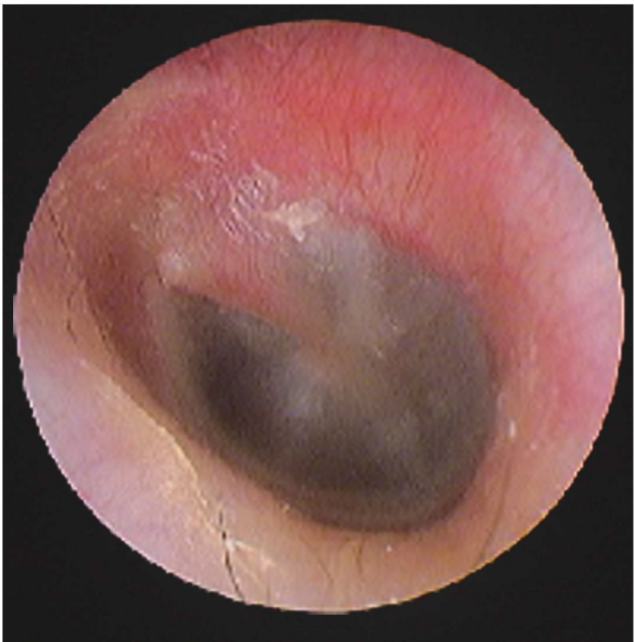

Right eardrum