

Diagnostic Hysteroscopy

18 June 2017

Dr William TREMBLAY

+33176953554

contact@delmont-imaging.com

University diploma in hysteroscopy



Jade VIDAL

Born 17 April 1982

+33675860578



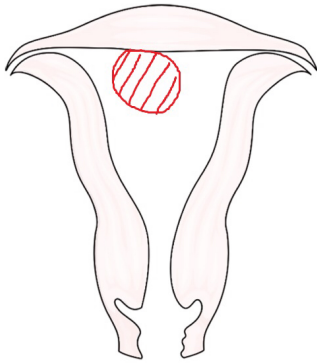

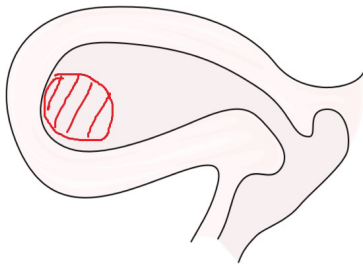

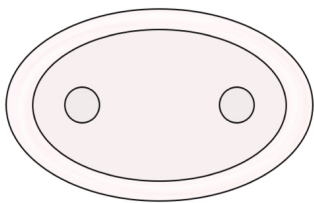

Durée :

LMP: 18/06/2017

Gestivity: 0

Parity: 0

Treatment: None

Liaison physician: Dr. Fari

Pelvic ultrasound: Normal

Indication: Control of the uterine cavity before ART

Position of the uterus: Anteverted

Cervix: Normal aspect

Cervical canal: Normal

Cervical path: Straight

Isthmus: Normal

Hysterometry: 7 cm

Right ostrium: Seen

Left ostrium: Seen

Uterine cavity: Standard sizes and shapes

Endometrium: Normal aspect in relation to the cycle

Pathologies: Type 0 fibroma of 25mm

Biopsy: Not carried out

Pain: 0

Dilatation: None

Method of anesthesia: Without anesthesia

Conclusion and comments: A type 0 fibroma of 25 mm to be resected in operative hysteroscopy

Dr William TREMBLAY
(Signature)

Diagnostic Hysteroscopy

18 June 2017

Dr William TREMBLAY

+33176953554

contact@delmont-imaging.com

University diploma in hysteroscopy



Jade VIDAL

Born 17 April 1982

+33675860578



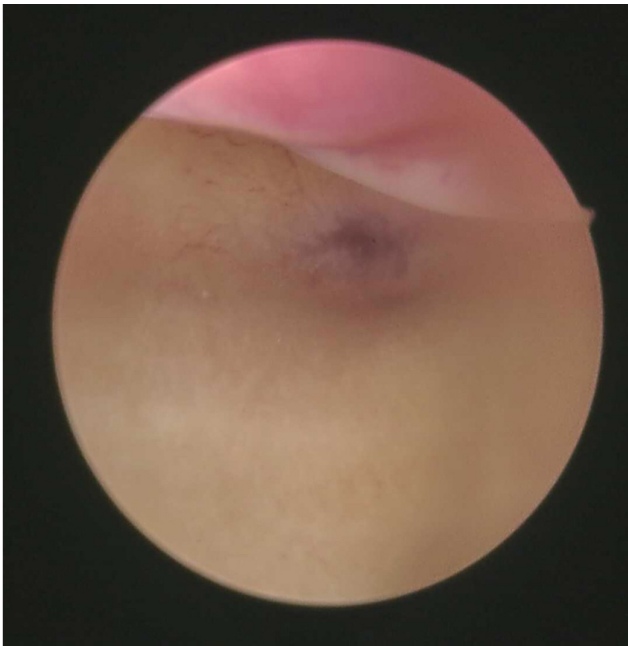

Left ostrium



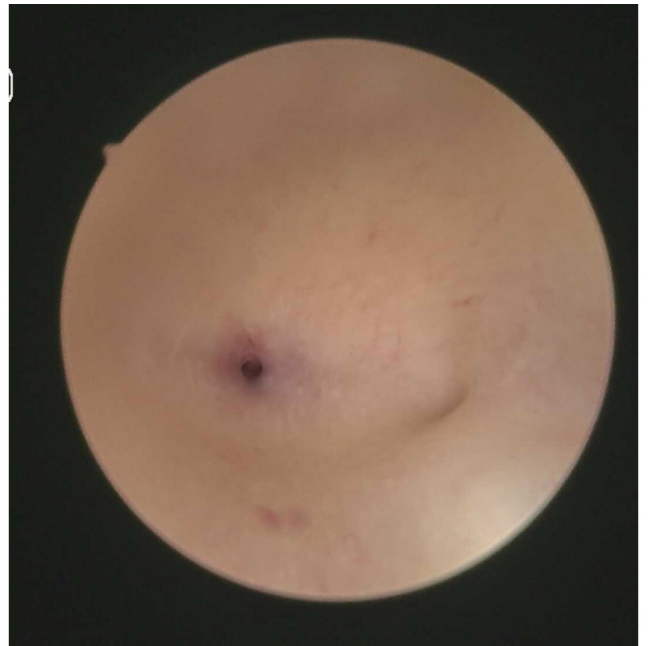

Right ostrium



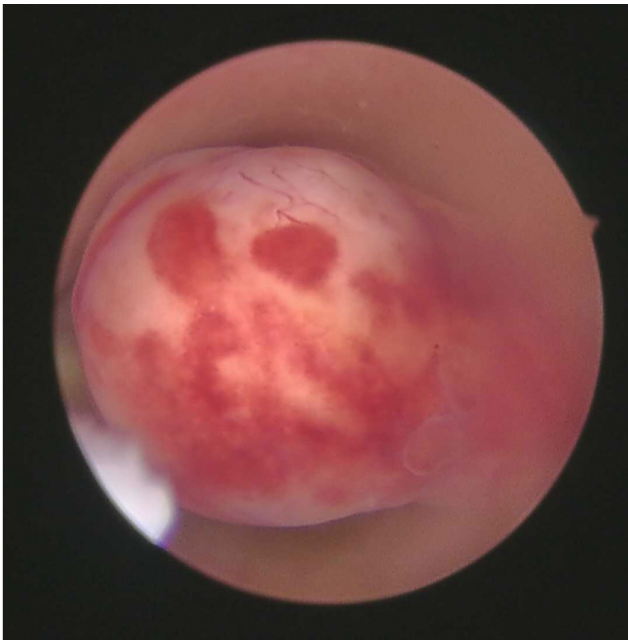

Type 0 fibroma



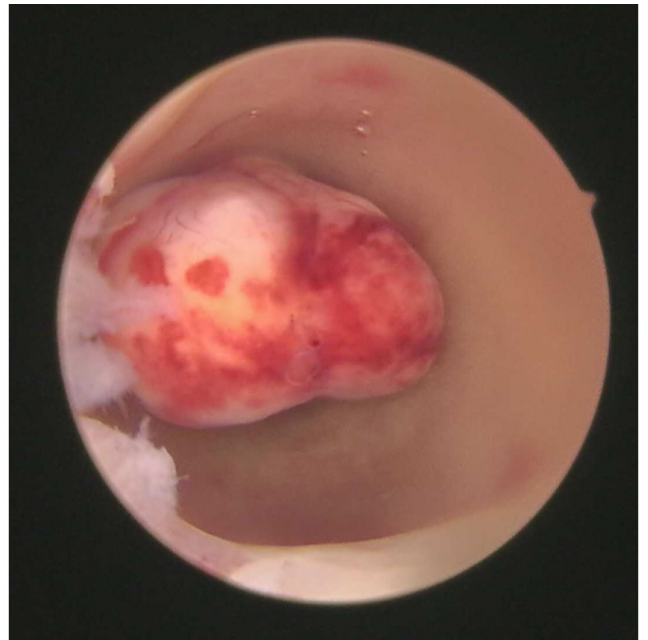

Uterine cavity