

Diagnostic Hysteroscopy

30 May 2017

Dr William TREMBLAY

+33176953554

contact@delmont-imaging.com

University diploma in hysteroscopy



Amina NYANG

Born 26 June 1988

+33644988575



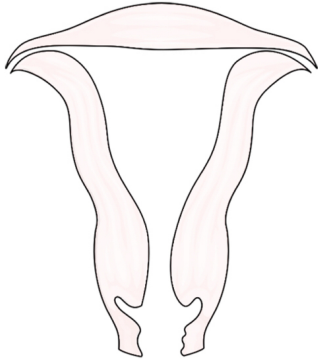

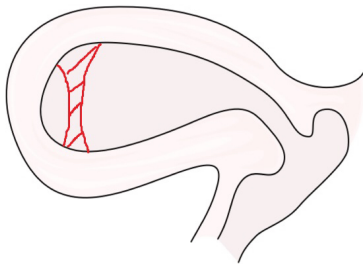

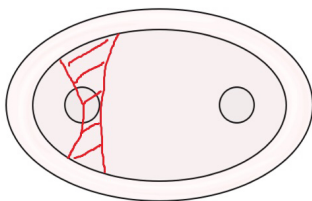

Durée : 08:40:00

LMP: 19/05/2017

Gestivity: 3

Parity: 0

Treatment: None

Liaison physician: Dr. Martin

Pelvic ultrasound: Normal

Indication: Assessment for repeated spontaneous miscarriages

Position of the uterus: Anteverted

Cervix: Normal aspect

Cervical canal: Normal

Cervical path: Straight

Isthmus: Normal

Hysterometry: 7 cm

Right ostrium: Seen

Left ostrium: Seen

Uterine cavity: Standard sizes and shapes

Endometrium: Normal aspect in relation to the cycle

Pathologies: Synechia but removed during the hysteroscopy

Biopsy: Not carried out

Pain: 2

Dilatation: None

Method of anesthesia: Without anesthesia

Conclusion and comments: Normal hysteroscopy after the synechia' removal

Dr William TREMBLAY
(Signature)

Diagnostic Hysteroscopy

30 May 2017

Dr William TREMBLAY

+33176953554

contact@delmont-imaging.com

University diploma in hysteroscopy



Amina NYANG

Born 26 June 1988

+33644988575



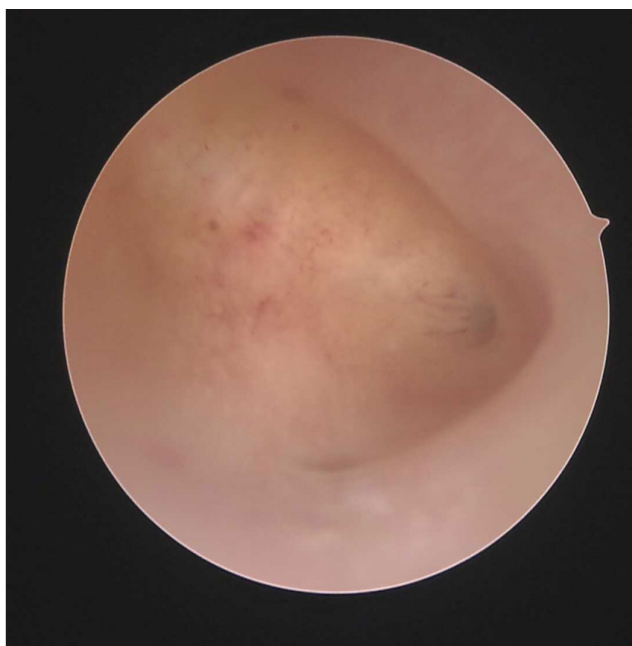

Left ostrium



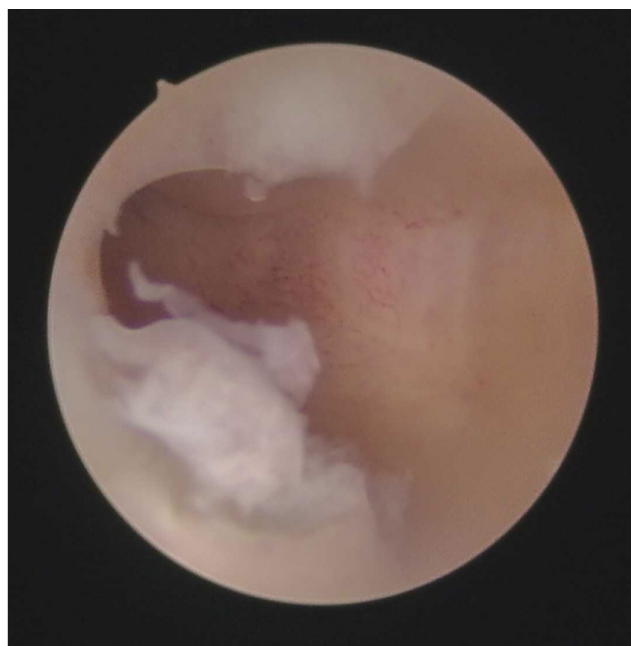

Synechia removal



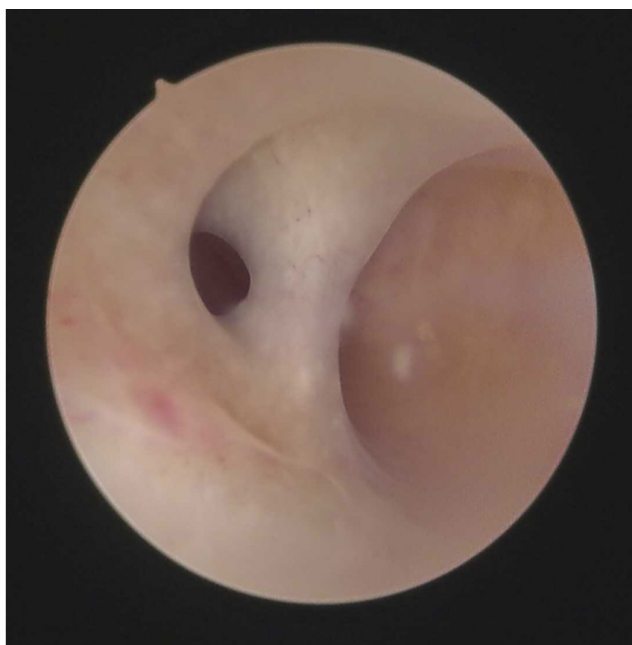

Synechia



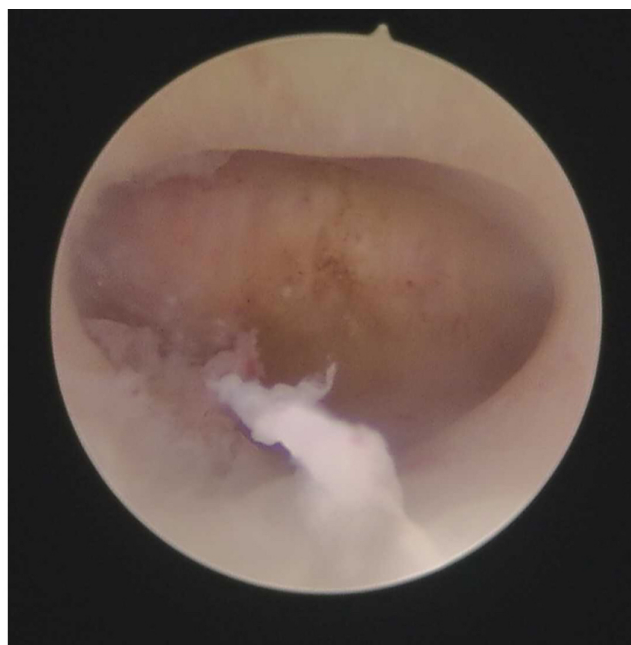

Uterine cavity