

Diagnostic Hysteroscopy

04 July 2017

Dr William TREMBLAY

+33176953554

contact@delmont-imaging.com

University diploma in hysteroscopy



Lauren JONES

Born 12 November 1961

+33652695974



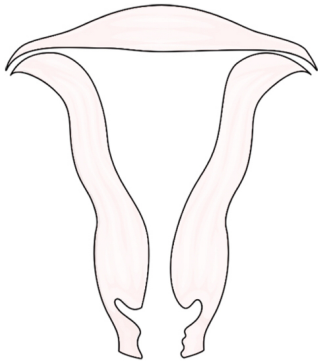

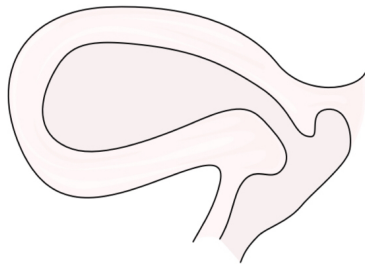

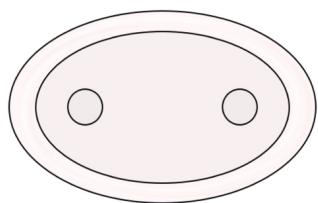

Durée :

LMP: 25/06/2017

Gestivity: 1

Parity: 1

Treatment: None

Liaison physician: Dr. Trousseau

Pelvic ultrasound: Normal

Indication: Post-operative control

Position of the uterus: Anteverted

Cervix: Normal aspect

Cervical canal: Normal

Cervical path: Straight

Isthmus: Normal

Hysterometry: 7 cm

Right ostrium: Seen

Left ostrium: Seen

Uterine cavity: Standard sizes and shapes

Endometrium: Normal aspect in relation to the cycle

Pathologies: None

Biopsy: Not carried out

Pain: 1

Dilatation: None

Method of anesthesia: Without anesthesia

Conclusion and comments: Normal hysteroscopy

Dr William TREMBLAY
(Signature)

Diagnostic Hysteroscopy

04 July 2017

Dr William TREMBLAY

+33176953554

contact@delmont-imaging.com

University diploma in hysteroscopy



Lauren JONES

Born 12 November 1961

+33652695974



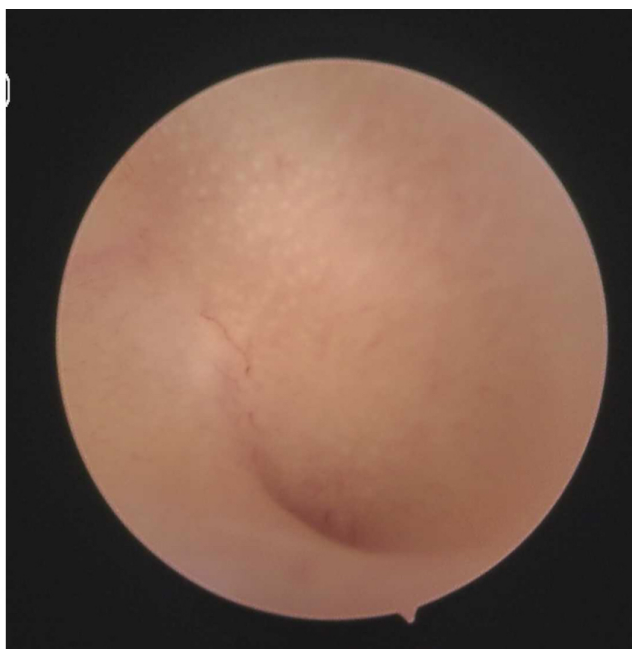

Left ostium



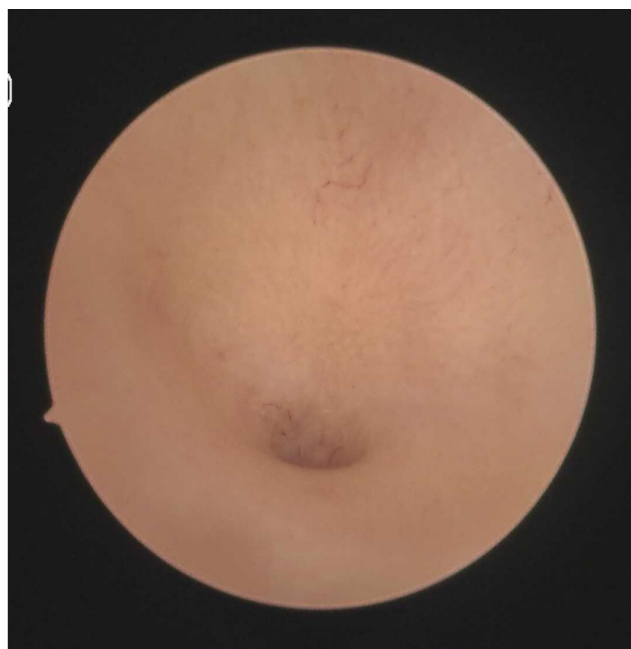

Right ostium



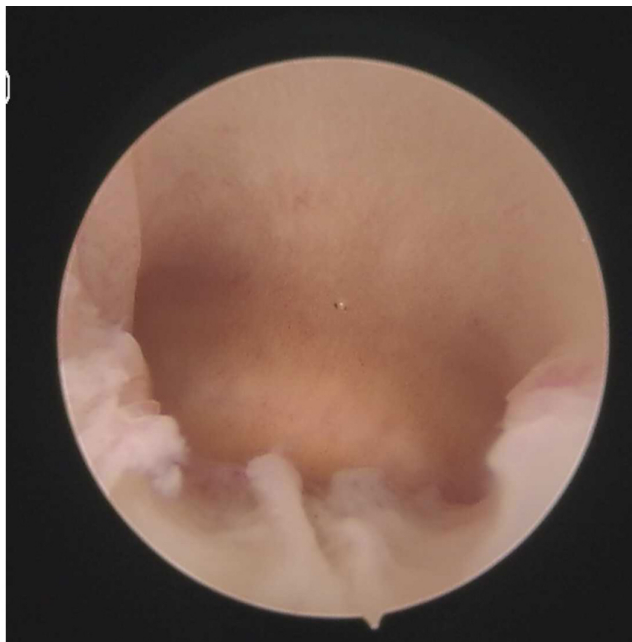

Uterine cavity



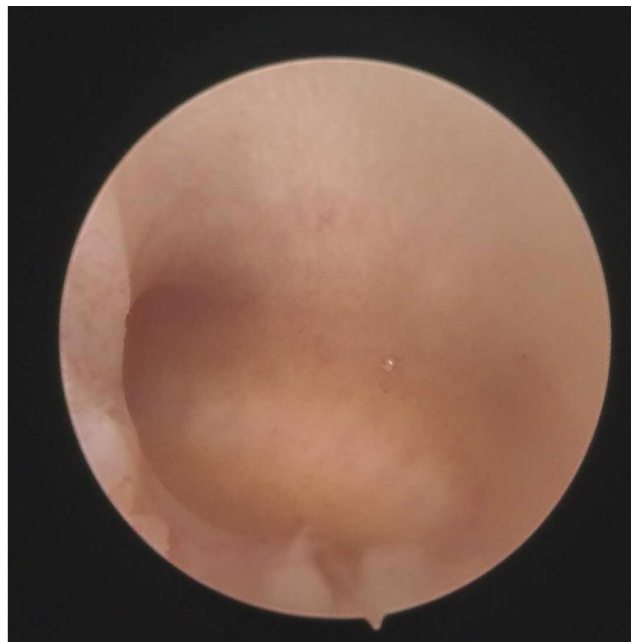

Uterine cavity